STATE-OF-THE-ART CLINICAL SURGERY



State-of-the-art surgery for pancreatic cancer

Anna Nießen¹ · Thilo Hackert¹ D

Received: 28 September 2021 / Accepted: 14 October 2021 © The Author(s) 2021

Abstract

Background The development of surgical techniques and specialization and specifically complication management in pancreatic surgery have improved surgical outcomes as well as oncological results in pancreatic surgery in recent decades. Historical morbidity and especially mortality rates of up to 80% have decreased to below 5% today. This review summarizes the current state of the art in pancreatic cancer surgery.

Methods The present literature and clinical experience are summarized to give an overview of the present best practice in pancreatic surgery as one of the most advanced surgical disciplines today.

Results Based on the available literature, three important aspects contribute to best patient care in pancreatic surgery, namely, surgical progress, interdisciplinary complication management, and multimodal oncological treatment in case of pancreatic cancer. In addition, minimally invasive and robotic procedures are currently fields of development and specific topics of research.

Conclusion In experienced hands, pancreatic surgery—despite being one of the most challenging fields of surgery—is a safe domain today. The impact of multimodal, especially adjuvant, therapy for oncological indications is well established and evidence-based. New technologies are evolving and will be evaluated with high-evidence studies in the near future.

Keywords Pancreatic cancer · Surgery · Technical advances · Extended resections

Background

Historically, pancreatic cancer surgery—evolving in the second half of the twentieth century—has been burdened by a high morbidity as well as mortality rate. Following the pioneer work of Walther Kausch and Allan Whipple, who actually did operate on ampullary cancers, surgery for tumors of the head of the pancreas had been spreading around the world, initially with disappointing results [1, 2]. Because of a high percentage of surgical failure as well as disappointing oncological results, it took a long time to establish even those procedures that today are regarded as standard resections and especially to gain acceptance to perform such kind of surgery. Only during the last two decades, not only standard pancreatic resections have been established and supported by scientific evidence, but also more extended

Published online: 09 November 2021



procedures have overcome the stage of experimental surgical approaches [3–6]. This has gone hand in hand with the development of modern complication management, mainly based on interventional radiological therapy—thus preventing re-operations for a large proportion of patients and improving results of surgery [7]. In addition, with regard to pancreatic cancer surgery, the implementation of adjuvant therapy has led to a substantial improvement of oncological results and justifying radical and extended surgical approaches [8, 9]. Besides this, recent developments have led to the implementation of minimally invasive and especially robotic procedures in the treatment corridors of pancreatic cancer. This reflects a general trend of extending the indications for minimally invasive as well as robotic surgery under the assumption of a potential benefit of such approaches in terms of faster recovery and—with specific regard to pancreatic cancer—allowing patients to proceed to adjuvant therapy quicker and possibly more often [10, 11]. In parallel to the above-mentioned facts, more and more evidence has been and is created on both new and advanced surgical techniques as well as on multimodal therapy strategies. This underlines the need not only to proceed in a very

[☐] Thilo Hackert

Thilo.Hackert@med.uni-heidelberg.de

Department of General, Visceral and Transplantation Surgery, University Hospital of Heidelberg, Im Neuenheimer Feld 420, 69120 Heidelberg, Germany

special field of surgery but also to accompany this with studies with the aim of creating evidence and improve treatment pathways on an evidence-based level.

The aim of the present review is to give an overview on the currently available literature on technical as well as oncological developments and aspects in pancreatic cancer surgery with a critical appraisal of these topics. Furthermore, future directions and fields of surgical research are discussed.

Surgery in a multimodal treatment approach

During the last twenty years, it has been well established that all surgical approaches to pancreatic cancer need to be supplemented by adjuvant therapy. This has been based on large multicenter randomized controlled trials such as the ESPAC or PRODIGE trials that showed a clear survival benefit when resection of pancreatic cancer was followed by adjuvant treatment with chemotherapy for 6 months [9, 12]. In contrast, no benefit for adjuvant chemoradiation could be demonstrated so far. Therefore, resection and adjuvant chemotherapy represent the standard of care today with adjuvant mFOLFIRINOX as the most effective therapy regimen, alternatively replaced by gemcitabine/capecitabine if the patient's condition does not allow the use of mFOL-FIRINOX. Other treatment protocols, i.e., gemcitabine/nabpaclitaxel could not show a superiority to gemcitabine mono which was the standard in the past and should today only be used in frail patients who cannot receive more effective

The current debate on neoadjuvant treatment is certainly the most controversial, yet evolving, field in pancreatic cancer treatment. Whereas it remains clear that resectable pancreatic cancer patients should not be treated with a neoadjuvant therapy outside clinical studies, in borderline resectable patients, the situation remains more difficult. In resectable pancreatic cancer, studies on neoadjuvant therapy have failed to show any advantage in terms of survival compared to the benchmarks set by the above-mentioned adjuvant studies achieving 2.5 to 4.5 years of median survival. In borderline resectable pancreatic cancer patients, the current evidence also fails to show a clear survival advantage, and despite of available randomized trials, their outcomes have been partly disappointing, showing median survival times of 17 months (PREOPANC) or 28 months [13]. The most recent ESPAC-5 study as well as the ALLIANCE study showed that neoadjuvant therapy by FOLFIRINOX could be effective and confirmed that the addition of radiation is probably not only ineffective but also potentially harmful [14, 15]. Yet, there is no standardization on any neoadjuvant approach and many protocols including chemotherapy or sequential chemoradiation are used around the world despite the lack of evidence.

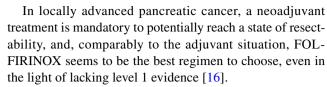

In the context of neoadjuvant therapy, the concept of resectability is a current point of debate as well. Traditionally, resectability was based on mere anatomical criteria. Since then, there have been different concepts that respect the idea of biological tumor behavior as well as patient-related conditional factors beyond surgical aspects of technical resectability. Consequently, an anatomically resectable situation may still change to a biological or conditional borderline or even unresectable situation [17]. These considerations underline the ongoing development of selecting the right patients who benefit from surgery—an unquestionable purpose that neoadjuvant treatment may serve for and which is still undergoing considerable changes with new criteria being proposed, including inflammatory response, liquid biopsy markers, and genomic mutations [18].

Technical aspects of pancreatic cancer surgery

General surgical techniques

Several substantial modifications have been introduced since Allan Whipple promoted partial pancreatoduodenectomy which had been originally described by Walther Kausch more than a century ago [19]. The initial two-staged procedure has been modified by Whipple himself to a one-stage operation, anecdotally caused by the visit of a group of European surgeons coming to Columbia University in New York to learn about the new procedure and stimulating Whipple to perform the operation in one step. After the classical Whipple operation had been performed for four decades with a resection of the stomach, Traverso and Longmire introduced the modification of a pylorus-preserving procedure without compromising oncological radicality [20]. Though being regarded as the more physiological procedure, pylorus preservation has been suspected to be a promoting factor for the complication of delayed gastric emptying (DGE)—a still poorly understood and unsolved clinical problem. However, recent randomized controlled trials on this topic have investigated the resection of the pylorus to reduce DGE without confirming a beneficial effect of pyloric resection [21]. Consequently, today's standard of care remains the pylorus preserving modification. The same observation with regard to DGE has been made for the route of reconstruction, namely, the question if an ante- or retrocolic route may be superior in order to reduce DGE. Meanwhile, high-level evidence has shown that both options are possible and do not significantly



impact the incidence of DGE, leaving the decision up to the surgeon's discretion [22].

Other specific aspects in pancreatic cancer surgery include the techniques of "artery first," "uncinate first," "triangle resection," "arterial divestment," "RAMPS," "DP-CAR," and venous as well as arterial vascular resections. "Artery first" described the technique of approaching the superior mesenteric artery as the initial step of the procedure to evaluate a possible arterial tumor involvement. The mesenteric artery can be approached from different directions with at least six pathways having been described [23]. These include left or right infracolic as well as superior transmesocolic approaches. These approaches should be routinely used especially in case of any doubt of an arterial involvement. A recent meta-analysis comparing artery-first vs. standard resection with more than 1400 patients showed less blood loss and transfusion as well as a higher rate of R0 resections and a shorter hospital stay when an artery-first approach was used [24]. In contrast, these findings were not confirmed by a randomized trial including 153 patients that failed to confirm the advantage in terms of a radical R0 resection [25]. However, it has to be kept in mind that the initial step of approaching the artery first does not automatically imply a true radical resection technique afterwards as the number of harvested lymph nodes was similar in this study, but there was a considerably higher rate of R1 resections in positions other than the medial margin (i.e., pancreatic transection margin 7% standard vs. 28% artery first). This underlines that an artery first approach needs to be combined with a radical soft tissue removal (see below). The "uncinate first" approach describes a technique where the resection is carried out in a caudo-cranial technique, thereby starting with the dissection of the uncinate process from the transverse mesocolon and especially the superior mesenteric vein and artery—in contrast to the classical dissection starting with the division of the cranial portion of the retropancreatic soft tissue [26]. The uncinate first technique allows a meticulous control of the vessels from the beginning of the resection phase on and requires a division of the first jejunal loop followed by skeletonization and transposition of the loop to the right side of the mesenteric axis in the beginning of the resection phase. After lifting the specimen on the right side, the mesenteric vessels are clearly exposed and guide the further resection until the skeletonization is completed. It can be combined with an artery first approach and other techniques and be performed laparoscopically or robotically. Regarding procedure-specific outcomes, lymph node harvest, R0 resection rates, operative time, and median length of hospital stay at least equal conventional approaches, some studies even report superior outcomes with less blood loss and a shorter time to oral intake [27, 28].

With the increasing application of neoadjuvant therapy in pancreatic cancer, especially in locally advanced disease, surgical strategies and concepts have been developed for cases which have been downstaged or shown a stable course. The "triangle" operation was initially described as a method of radical resection after neoadjuvant therapy in locally advanced pancreatic cancer [29]. The rationale of the procedure is the observation that after neoadjuvant therapy, conventional imaging fails to differentiate between actual tumor abutment/encasement and fibrotic residual tissue around the vascular structures. The technique comprises a frozen section proof of no viable tumor tissue around the arterial structures (celiac axis, hepatic artery, superior mesenteric artery) allowing a sharp dissection without an arterial resection or reconstruction with the removal of all lymphatic and neural tissue structures to the basis of celiac axis and superior mesenteric artery. The venous porto-mesenteric vessels—in contrast to the arterial structures—have to be resected and replaced during the procedure in a high proportion of patients. This radical artery-sparing approach results in an anatomic triangle bordered by the superior mesenteric artery, celiac axis, and portal vein. It is essential that the arteries are reached on the adventitial layer which opens longitudinally and allows for complete lymphadenectomy and soft tissue removal of the respective area. Besides its use in locally advanced pancreatic cancer, a triangle operation can—and potentially should be—carried out in all resectable as well as borderline resectable tumors in the light of a truly radical surgical approach [30, 31].

Another related technical approach in patients after neoadjuvant therapy has been described as the "periarterial divestment" technique [32]. This technique comparably aims at a radical tumor clearance without arterial resection and is characterized by entering the adventitial layer between the arterial wall and remnant tumor/fibrotic tissue. Once this layer is opened, it is the guiding plane for dissection and allows the surgeon to avoid an arterial resection in a considerable proportion of patients.

Radical antegrade modular pancreatosplenectomy (RAMPS) describes the systematic radical surgical approach in distal pancreatectomy [33]. It is characterized by anatomic landmarks including the left-sided portal vein as well as the aorta with the celiac axis and superior mesenteric artery as the left-sided borders and the left kidney vein and diaphragm as the inferior and superior borders, respectively. Posteriorly, the location and extension of the tumor defines the choice of procedure. This is either an anterior RAMPS including Gerota's fascia, the prerenal fat on the surface of the adrenal gland and upper half of the kidney or a posterior RAMPS which includes the left adrenal gland, all retroperitoneal fat tissue and leaving the muscle layer of the abdominal wall as the posterior border of dissection. This procedure can lead to R0 resection rates as high as 90%' however, its influence on recurrence-free and overall survival remains controversial.



Distal pancreatectomy with celiac axis resection (DP-CAR) is a modification of the Appleby procedure, originally developed for gastric cancer surgery [34]. It is suitable for a subgroup of pancreatic cancer patients in whom only the celiac axis is involved, whereas aorta, superior mesenteric artery, and gastroduodenal artery are not involved. In this patient group, DP-CAR allows a radical tumor removal and can lead to a margin-negative resection with a median overall survival ranging between 16 and 32 months comparable to resectable pancreatic cancer [35]. The crucial point in this procedure is the arterial liver perfusion via retrograde inflow from the superior mesenteric artery, inferior pancreatico-duodenal artery, and the gastroduodenal artery. Some centers have described the technique of preoperative hepatic artery embolization to precondition arterial flow and finally allow DP-CAR in a larger proportion of patients than without embolization [36]. Despite such modifications, DP-CAR has traditionally been burdened by high rates of morbidity (50–80%) as well as mortality, varying between 3.5 and 17% [35]. As shown for many surgical pancreas procedures, these outcomes are depending on the center's case load which result in three- to five-fold differences in mortality (18% in low volume vs. 3.5-6% in high volume centers, respectively). Furthermore, oncological outcomes of DP-CAR can be improved when embedded in a neoadjuvant therapy concept.

Overall, artery first, uncinate first, triangle operation, periarterial divestment, RAMPS, and DP-CAR are complementary modern techniques in pancreatic cancer surgery which are vessel-oriented and allow not only resections in patients that historically were regarded as unresectable, but also the removal of all putatively tumor-infiltrated soft tissue with the aim of an increased rate of R0 resection combined with a decreased risk of local recurrence.

Vascular resection techniques

Venous resection

Vascular resection during pancreatic cancer surgery has been described since the 1950s [37]. However, until the 1990s, there has not been a widespread acceptance for such procedures, despite reports describing en bloc pancreatoduodenectomy with vein resection with reasonable results [38]. In the meantime, venous resections have become a routine surgical procedure in high volume centers and have been applied for all types of resections including pancreaticoduodenectomy, distal, or total pancreatectomies. Depending on tumor location and extent of resection, four types of venous reconstruction can be differentiated and have been defined [39]. Surgical outcomes show that pancreatectomy with venous resection requires longer operative time and leads

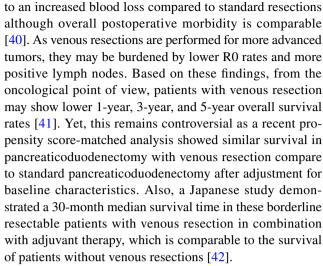

This underlines the need to perform a venous resection whenever required to achieve negative resection margins and not to compromise radicality by avoidance of vascular resection. However, the effects of neoadjuvant therapy in this setting cannot be finally answered until results from larger high-level evidence studies are available.

Arterial resection

In contrast to DP-CAR as an arterial resection where no vascular reconstruction is required, pancreatic resections with major arterial reconstruction have had—and partially still have—a questionable reputation due to both a high morbidity and mortality as well as potentially poor oncological outcomes [43]. However, in recent years, several large studies have demonstrated that these problems can be overcome by passing a learning curve with a respective case load and complication management facilities as well as a multimodal treatment approach. Single-center series including between 34 and 195 patients show good surgical outcomes with morbidity and mortality rates of approximately 50% and mortality of as low as 3–5% in experienced hands [44–46]. Furthermore, median survival times of 29 months and up to 25% 5-year survival justify this approach as an important tool in modern pancreatic cancer surgery after proper patient selection.

Minimally invasive and robotic surgery

Open surgery remains the standard of surgical care for partial and total pancreatoduodenectomy. Some recent studies show that minimally invasive techniques (laparoscopic/robotic) can reduce the morbidity of pancreatectomies without having a negative impact on cancer outcome. After two randomized controlled trials showed potential advantages of laparoscopic pancreatoduodenectomy, these results were challenged by the Dutch LEOPARD 2 trial which reported



an increased mortality in the laparoscopic group and was—therefore—stopped prematurely [47]. A subsequent meta-analysis, however, did not confirm the potential inferiority of the laparoscopic approach, but rather showed that applying laparoscopic techniques is a matter of learning curve and case load [48]. In line with this, a recent Chinese multicenter randomized trial on laparoscopic vs. open partial pancreatoduodenectomy including 656 patients has shown similar perioperative outcomes in terms of morbidity, mortality, and radicality of resection [49]. In the laparoscopic group, hospital stay was reduced by one day as the only significant result. Thus, as this difference is marginal, long-term results are not available, and this procedure is associated with a long learning curve; it cannot be recommended as a routine approach.

In contrast, minimally invasive distal pancreatectomy can be recommended as the standard approach for tumors of the body and the tail of the pancreas. There is level I evidence for a superiority in terms of postoperative delayed gastric emptying, time to functional recovery, and length of hospital stay [50, 51].

Robotic approaches have to date only been reported in observational patient cohorts. Therefore, no evidence-based recommendation can currently be given. In centers with the respective expertise, robotic approaches seem to be not only feasible but also potentially advantageous in terms of blood loss, time to recovery, and length of hospital stay without compromising oncological radicality [52]. Also, extended robotic approaches in pancreatic cancer surgery, including pancreatoduodenectomy with venous resection and DP-CAR, have been reported with good outcomes. These findings remain to be confirmed in larger series and are—as all advanced surgical procedures—depending on an extensive experience of the surgeon as well as the center. Current randomized and thereby high-level evidence studies on the impact of robotics in pancreatic cancer surgery are ongoing and focus not only on perioperative but also on long-term oncological results.

Complication management

The importance of an adequate complication management in pancreatic surgery is unquestionable, and the contribution of an interdisciplinary team approach to this—including interventional radiologists, anesthesiologists, endoscopists, and surgeons—is an essential backbone of the surgical treatment of pancreatic cancer patients. As soon as 2003, it was shown that radiological interventions, mainly for intraabdominal fluid collections due to undrained postoperative pancreatic fistulas but also for control of arrosional postpancreatectomy hemorrhage, can prevent the need for re-operation in a high proportion of patients postoperatively and reduces morbidity-associated mortality [7]. A further field of non-surgical

complication management includes the interventional therapy for postoperative bile leakage following pancreatoduodenectomy by percutaneous transhepatic cholangio-drainage as well as endoscopic therapy of intraluminal bleeding (i.e., located at the duodeno- or gastro-jejunostomy) and endoscopic ultrasound-guided drainage of postoperative fluid collections following distal pancreatectomy. All of these measures certainly need to be accompanied by an appropriate intensive care medicine therapy if necessary. If this is not guaranteed, complications need to be solved surgically which is not state of the art today as it is burdened by a very high subsequent morbidity and mortality which has been well investigated and shown to be inferior—even finally resulting in a failure to rescue. Therefore, surgical complication management is reserved for early (<24 h) postoperative complications such as immediate postoperative bleeding which can easily be managed by re-operation. In all other situations, a surgical re-intervention, such as for complicated septic postoperative fistula or uncontrolled late postpancreatectomy hemorrhage, must be regarded as an "ultima ratio" approach as outcome is often poor. Despite this restrictive policy, there are certain patients who do require surgical management. A recently described and still controversially discussed situation for a (potentially early) re-operation with remnant pancreatectomy is the occurrence of a severe postoperative remnant pancreatitis, an event occurring in up to 15% of all patients after partial pancreatoduodenectomy. If not managed surgically, this complication leads to a fatal outcome in up to 55% of the patients [53, 54].

Future directions

The future of pancreatic cancer surgery comprises three main aspects. The first aspect is the upcoming stratification of patients who will benefit from a resection and the definition of the correct pathways regarding upfront resection and adjuvant therapy or the choice of neoadjuvant therapy. If neoadjuvant therapy is chosen, the correct type of therapy needs to be defined, potentially not based on anatomical criteria or other routine markers available today, but rather on molecular stratification retrieved by tissue or liquid biopsy. The second aspect is the impact of minimally-invasive and robotic procedures that will gain importance and – comparably to the above mentioned - the challenge will be the correct selection of patients for such procedures. With the implementation of image guidance and other upcoming technologies, these procedures will be extended and potentially allow very precise and eventually also individually tailored resections. Thirdly, as a general conclusion of the latter points, pancreatic cancer treatment—either by surgery or by medical oncological medical approaches alone—will be a subject of



individualized and patient targeted considerations as this can be expected for most fields of oncology in the future. These decisions could be supported by artificial intelligence and its possibility to create therapy algorithms that are not yet possible to date. Still, there is an urgent need to proceed with research in this field to allow for best treatment options and therapy decisions as pancreatic cancer is still on the rise and is projected to represent the second most common cause of cancer death in the Western countries in the next decade.

Conclusion

During the past two decades, surgery for pancreatic cancer has been changing and developing rapidly with specific technical approaches. These techniques and an adequate perioperative complication management allow extended resections with low mortality and strengthen the impact of surgery as the backbone of any potentially curative approach for pancreatic cancer patients. In addition, multimodal treatment has evolved mainly with the establishment of adjuvant chemotherapy as the standard of care for every patient. The impact of neoadjuvant treatment is unquestionable in patients diagnosed with locally advanced pancreatic cancer and allows resection in a considerable proportion of these patients afterwards. Neoadjuvant therapy for resectable cancer is not based on any high-level evidence; however, in borderline resectable situations, studies are ongoing and will provide data in the near future. New technical approaches including robotic resections are emerging, and their actual value is intensely investigated.

Declarations

Ethics approval This article does not contain any studies with human participants or animals performed by any of the authors.

Conflict of interest The authors declare no competing interests.

Open Access This article is licensed under a Creative Commons Attribution 4.0 International License, which permits use, sharing, adaptation, distribution and reproduction in any medium or format, as long as you give appropriate credit to the original author(s) and the source, provide a link to the Creative Commons licence, and indicate if changes were made. The images or other third party material in this article are included in the article's Creative Commons licence, unless indicated otherwise in a credit line to the material. If material is not included in the article's Creative Commons licence and your intended use is not permitted by statutory regulation or exceeds the permitted use, you will need to obtain permission directly from the copyright holder. To view a copy of this licence, visit http://creativecommons.org/licenses/by/4.0/.

References

- Crile G Jr (1970) The advantages of bypass operations over radical pancreatoduodenectomy in the treatment of pancreatic carcinoma. Surg Gynecol Obstet 130(6):1049–1053
- Shapiro TM (1975) Adenocarcinoma of the pancreas: a statistical analysis of biliary bypass vs Whipple resection in good risk patients. Ann Surg 182(6):715–721
- 3. Michelassi F, Erroi F, Dawson PJ, Pietrabissa A, Noda S, Handcock M et al (1989) Experience with 647 consecutive tumors of the duodenum, ampulla, head of the pancreas, and distal common bile duct. Ann Surg 210(4):544–556
- Nakase A, Matsumoto Y, Uchida K, Honjo I (1977) Surgical treatment of cancer of the pancreas and the periampullary region: cumulative results in 57 institutions in Japan. Ann Surg 185(1):52–57
- Yeo CJ, Cameron JL, Sohn TA, Lillemoe KD, Pitt HA, Talamini MA et al (1997) Six hundred fifty consecutive pancreaticoduodenectomies in the 1990s: pathology, complications, and outcomes. Ann Surg 226(3):248–257
- Trede M, Schwall G, Saeger HD (1990) Survival after pancreatoduodenectomy. 118 consecutive resections without an operative mortality. Ann Surg 211(4):447–58
- Sohn TA, Yeo CJ, Cameron JL, Geschwind JF, Mitchell SE, Venbrux AC, Lillemoe KD (2003) Pancreaticoduodenectomy: role of interventional radiologists in managing patients and complications. J Gastrointest Surg 7(2):209–219
- 8. Klaiber U, Hackert T, Neoptolemos JP (2019) Adjuvant treatment for pancreatic cancer. Transl Gastroenterol Hepatol 4:27
- Conroy T, Hammel P, Hebbar M, Ben Abdelghani M, Wei AC, Raoul JL, Choné L, Francois E, Artru P, Biagi JJ, Lecomte T, Assenat E, Faroux R, Ychou M, Volet J, Sauvanet A, Breysacher G, Di Fiore F, Cripps C, Kavan P, Texereau P, Bouhier-Leporrier K, Khemissa-Akouz F, Legoux JL, Juzyna B, Gourgou S, O'Callaghan CJ, Jouffroy-Zeller C, Rat P, Malka D, Castan F, Bachet JB, Canadian Cancer Trials Group and the Unicancer-GI-PRODIGE Group (2018) FOLFIRINOX or Gemcitabine as Adjuvant Therapy for Pancreatic Cancer. N Engl J Med. 379(25):2395-2406
- Kinny-Köster B, Habib JR, Javed AA, Shoucair S, van Oosten AF, Fishman EK, Lafaro KJ, Wolfgang CL, Hackert T, He J (2021) Technical progress in robotic pancreatoduodenectomy: TRI-ANGLE and periadventitial dissection for retropancreatic nerve plexus resection. Langenbecks Arch Surg. https://doi.org/10.1007/ s00423-021-02261-2
- Zureikat AH, Beane JD, Zenati MS, Al Abbas AI, Boone BA, Moser AJ, Bartlett DL, Hogg ME, Zeh HJ 3rd (2021) 500 Minimally invasive robotic pancreatoduodenectomies: one decade of optimizing performance. Ann Surg 273(5):966–972
- Neoptolemos JP, Palmer DH, Ghaneh P, Psarelli EE, Valle JW, Halloran CM et al (2017) Comparison of adjuvant gemcitabine and capecitabine with gemcitabine monotherapy in patients with resected pancreatic cancer (ESPAC-4): a multicentre, openlabel, randomised, phase 3 trial. Lancet (London, England) 389(10073):1011–1024
- Versteijne E, Suker M, Groothuis K, Akkermans-Vogelaar JM, Besselink MG, Bonsing BA et al (2020) Preoperative chemoradiotherapy versus immediate surgery for resectable and borderline resectable pancreatic cancer: results of the Dutch randomized phase III PREOPANC trial. J Clin Oncol 38:1763–1773
- 14. Ghaneh P, Palmer DH, Cicconi S, Halloran C, Psarelli EE, Rawcliffe CL, Sripadam R, Mukherjee S, Wadsley J, Al-Mukhtar A, Jiao LR, Wasan HS, Carter R, Graham JS, Ammad F, Evans J, Tjaden C, Hackert T, Buchler MW, Neoptolemos JP, European Study Group for Pancreatic Cancer (ESPAC) (2020)



- ESPAC-5F: Four-arm, prospective, multicenter, international randomized phase II trial of immediate surgery compared with neoadjuvant gemcitabine plus capecitabine (GEMCAP) or FOL-FIRINOX or chemoradiotherapy (CRT) in patients with border-line resectable pancreatic cancer. Journal of Clinical Oncology 38(15_suppl):4505–4505
- 15. Katz MHG, Shi Q, Meyers JP, Herman JM, Choung M, Wolpin BM, Ahmad S, de Wilton Marsh R, Schwartz LH, Behr S, Frankel WL, Collisson EA, Leenstra JL, Williams TM, Vaccaro GM, Venook AP, Meyerhardt JA, O'Reilly EM (2021) Alliance A021501: Preoperative mFOLFIRINOX or mFOLFIRINOX plus hypofractionated radiation therapy (RT) for borderline resectable (BR) adenocarcinoma of the pancreas. J Clin Oncol 39(3_suppl):377–377
- Hackert T, Sachsenmaier M, Hinz U, Schneider L, Michalski CW, Springfeld C, Strobel O, Jäger D, Ulrich A, Büchler MW (2016) Locally advanced pancreatic cancer: neoadjuvant therapy with Folfirinox results in resectability in 60% of the patients. Ann Surg 264(3):457–463
- Isaji S, Mizuno S, Windsor JA, Bassi C, Fernández-Del Castillo C, Hackert T et al (2018) International consensus on definition and criteria of borderline resectable pancreatic ductal adenocarcinoma 2017. Pancreatology 18:2–11
- 18. Oba A, Del Chiaro M, Satoi S, Kim SW, Takahashi H, Yu J, Hioki M, Tanaka M, Kato Y, Ariake K, Wu YHA, Yosuke I, Takahashi Y, Hackert T, Wolfgang CL, Besselink MG, Schulick RD, Nagakawa Y, Isaji S, Tsuchida A, Endo I (2021) New criteria of resectability for pancreatic cancer: a position paper by the Japanese Society of Hepato-Biliary-Pancreatic Surgery (JSHBPS). JSHBPS
- Whipple AO (1945) Pancreaticoduodenectomy for islet carcinoma: a five-year follow-up. Ann Surg 121:847–852
- Traverso LW, Longmire WP Jr (1978) Preservation of the pylorus in pancreaticoduodenectomy. Surg Gynecol Obstet 146(6):959–962
- Klaiber U, Probst P, Strobel O, Michalski CW, Dörr-Harim C, Diener MK, Büchler MW, Hackert T (2018) Meta-analysis of delayed gastric emptying after pylorus-preserving versus pylorusresecting pancreatoduodenectomy. Br J Surg 105(4):339–349
- 22. Eshuis WJ, van Eijck CH, Gerhards MF, Coene PP, de Hingh IH, Karsten TM, Bonsing BA, Gerritsen JJ, Bosscha K, Spillenaar Bilgen EJ, Haverkamp JA, Busch OR, van Gulik TM, Reitsma JB, Gouma DJ (2014) Antecolic versus retrocolic route of the gastroenteric anastomosis after pancreatoduodenectomy: a randomized controlled trial. Ann Surg 259(1):45–51
- Sanjay P, Takaori K, Govil S, Shrikhande SV, Windsor JA (2012) "Artery-first" approaches to pancreatoduodenectomy. Br J Surg 99(8):1027–1035
- Ironside N, Barreto SG, Loveday B, Shrikhande SV, Windsor JA, Pandanaboyana S (2018) Meta-analysis of an artery-first approach versus standard pancreatoduodenectomy on perioperative outcomes and survival. Br J Surg 105(6):628–636
- 25. Sabater L, Cugat E, Serrablo A, Suarez-Artacho G, Diez-Valladares L, Santoyo-Santoyo J, Martín-Pérez E, Ausania F, Lopez-Ben S, Jover-Navalon JM, Garcés-Albir M, Garcia-Domingo MI, Serradilla M, Pérez-Aguirre E, Sánchez-Pérez B, Di Martino M, Senra-Del-Rio P, Falgueras-Verdaguer L, Carabias A, Gómez-Mateo MC, Ferrandez A, Dorcaratto D, Muñoz-Forner E, Fondevila C, Padillo J (2019) Does the artery-first approach improve the rate of R0 resection in pancreatoduodenectomy?: A multicenter, randomized, controlled trial. Ann Surg 270(5):738–746
- Hackert T, Werner J, Weitz J, Schmidt J, Büchler MW (2010) Uncinate process first—a novel approach for pancreatic head resection. Langenbecks Arch Surg 395:1161–1164
- Pędziwiatr M, Pisarska M, Małczak P, Major P, Wierdak M, Radkowiak D, Kulawik J, Dembiński M, Budzyński A (2017)

- Laparoscopic uncinate process first pancreatoduodenectomy-feasibility study of a modified "artery first" approach to pancreatic head cancer. Langenbecks Arch Surg 402(6):917–923
- 28 Chen XM, Sun DL, Zhang Y (2018) Laparoscopic versus open pancreaticoduodenectomy combined with uncinated process approach: a comparative study evaluating perioperative outcomes (Retrospective cohort study). Int J Surg 51:170–173
- Hackert T, Strobel O, Michalski CW, Mihaljevic AL, Mehrabi A, Müller-Stich B et al (2017) The TRIANGLE operation – radical surgery after neoadjuvant treatment for advanced pancreatic cancer: a single arm observational study. HPB 19:1001–1007
- 30 Rosso E, Zimmitto G, Ianelli A, Garatti M (2020) The "TRIAN-GLE Operation" by laparoscopy: radical pancreaticoduodenectomy with major vascular resection for borderline resectable pancreatic head cancer. Ann Surg Oncol. 27(5):1613–1614
- Klotz R, Hackert T, Heger P, Probst P, Hinz U, Loos M, Berchtold C, Mehrabi A, Schneider M, Müller-Stich BP, Strobel O, Diener MK, Mihaljevic AL, Büchler MW (2021) The TRIAN-GLE operation for pancreatic head and body cancers: early post-operative outcomes. HPB (Oxford) S1365–182X(21)00614–6
- Diener MK, Mihaljevic AL, Strobel O, Loos M, Schmidt T, Schneider M, Berchtold C, Mehrabi A, Müller-Stich BP, Jiang K, Neoptolemos JP, Hackert T, Miao Y, Büchler MW (2020) Periarterial divestment in pancreatic cancer surgery. Surgery S0039–6060(20)30597–3
- Strasberg SM, Drebin JA, Linehan D (2003) Radical antegrade modular pancreatosplenectomy. Surgery 133(5):521–527
- Appleby LH (1953) The coeliac axis in the expansion of the operation for gastric carcinoma. Cancer 6:704–707
- Klompmaker S, de Roii T, Korteweg JJ, van Dieren S, van Lienden KP, van Gulik TM, Busch OR, Besselink MG (2016) Systematic review of outcomes after distal pancreatectomy with coeliac axis resection for locally advanced pancreatic cancer. Br J Surg 103:941–949
- 36. Ueda A, Sakai N, Yoshitomi H, Furukawa K, Takayashiki T, Kuboki S, Takano S, Suzuki D, Kagawa S, Mishima T, Nakadai E, Miyazaki M, Ohtsuka M (2019) Is hepatic artery coil embolization useful in distal pancreatectomy with en bloc celiac axis resection for locally advanced pancreatic cancer? World J Surg Oncol 17(1):124
- Moore GE, Sako Y, Thomas LB (1951) Radical pancreateduodenectomy with resection and reanastomosis of the superior mesenteric vein. Surgery 30:550–553
- 38. Fortner JG (1973) Regional resection of cancer of the pancreas: a new surgical approach. Surgery 73:307–320
- Bockhorn M, Uzunoglu FG, Adham M, Imrie C, Milicevic M, Sandberg AA, Asbun HJ, Bassi C, Büchler M, Charnley RM, Conlon K, Cruz LF, Dervenis C, Fingerhutt A, Friess H, Gouma DJ, Hartwig W, Lillemoe KD, Montorsi M, Neoptolemos JP, Shrikhande SV, Takaori K, Traverso W, Vashist YK, Vollmer C, Yeo CJ, Izbicki JR, International Study Group of Pancreatic Surgery (2014) Borderline resectable pancreatic cancer: a consensus statement by the International Study Group of Pancreatic Surgery (ISGPS). Surgery. 155(6):977–88
- 40. Fancellu A, Petrucciani N, Porcu A, Deiana G, Sanna V, Ninniri C, Perra T, Celoria V, Nigri G (2020) The impact on survival and morbidity of portal-mesenteric resection during pancreaticoduodenectomy for pancreatic head adenocarcinoma: a systematic review and meta-analysis of comparative studies. Cancers (Basel) 12(7):1976
- Belfiori G, Fiorentini G, Tamburrino D, Partelli S, Pagnanelli M, Gasparini G, Castoldi R, Balzano G, Rubini C, Zamboni G, Crippa S, Falconi M (2021) Vascular resection during pancreatectomy for pancreatic head cancer: a technical issue or a prognostic sign? Surgery 169(2):403–410



- Murakami Y, Satoi S, Motoi F, Sho M, Kawai M, Matsumoto I, Honda G, Multicentre Study Group of Pancreatobiliary Surgery (MSG-PBS) (2015) Portal or superior mesenteric vein resection in pancreatoduodenectomy for pancreatic head carcinoma. Br J Surg. 102(7):837–46
- Mollberg N, Rahbari NN, Koch M, Hartwig W, Hoeger Y, Büchler MW, Weitz J (2011) Arterial resection during pancreatectomy for pancreatic cancer: a systematic review and metaanalysis. Ann Surg 254(6):882–893
- Loos M, Kester T, Klaiber U, Mihaljevic AL, Mehrabi A, Müller-Stich BM, Diener MK, Schneider MA, Berchtold C, Hinz U, Feisst M, Strobel O, Hackert T, Büchler MW (2020) Arterial resection in pancreatic cancer surgery: effective after a learning curve. Ann Surg. https://doi.org/10.1097/SLA.000000000000000000004054
- Tee MC, Krajewski AC, Groeschl RT, Farnell MB, Nagorney DM, Kendrick ML, Cleary SP, Smoot RL, Croome KP, Truty MJ (2018) Indications and perioperative outcomes for pancreatectomy with arterial resection. J Am Coll Surg 227(2):255–269
- Del Chiaro M, Rangelova E, Halimi A, Ateeb Z, Scandavini C, Valente R, Segersvärd R, Arnelo U, Verbeke CS (2019) Pancreatectomy with arterial resection is superior to palliation in patients with borderline resectable or locally advanced pancreatic cancer. HPB (Oxford) 21(2):219–225
- 47. van Hilst J, de Rooij T, Bosscha K, Brinkman DJ, van Dieren S, Dijkgraaf MG, Gerhards MF, de Hingh IH, Karsten TM, Lips DJ, Luyer MD, Busch OR, Festen S, Besselink MG, Dutch Pancreatic Cancer Group (2019) Laparoscopic versus open pancreatoduodenectomy for pancreatic or periampullary tumours (LEOP-ARD-2): a multicentre, patient-blinded, randomised controlled phase 2/3 trial. Lancet. Gastroenterol Hepatol. 4(3):199–207
- 48 Nickel F, Haney CM, Kowalewski KF, Probst P, Limen EF, Kalkum E, Diener MK, Strobel O, Müller-Stich BP, Hackert T (2020) Laparoscopic versus open pancreaticoduodenectomy: a systematic review and meta-analysis of randomized controlled trials. Ann Surg 271(1):54–66
- 49. Wang M, Li D, Chen R, Huang X, Li J, Liu Y, Liu J, Cheng W, Chen X, Zhao W, Li J, Tan Z, Huang H, Li D, Zhu F, Qin T, Ma J, Yu G, Zhou B, Zheng S, Tang Y, Han W, Meng L, Ke J, Feng F, Chen B, Yin X, Chen W, Ma H, Xu J, Liu Y, Lin R, Dong Y, Yu Y, Liu J, Zhang H, Qin R, Minimally invasive treatment group in the pancreatic disease branch of China's international exchange and promotion association for medicine and healthcare (MITG-P-CPAM) (2021) Laparoscopic versus open pancreatoduodenectomy for pancreatic or periampullary tumours: a multicentre, open-label, randomised controlled trial. Lancet Gastroenterol Hepatol. 6(6):438–447
- 50. de Rooij T, van Hilst J, van Santvoort H, Boerma D, van den Boezem P, Daams F, van Dam R, Dejong C, van Duyn E,

- Dijkgraaf M, van Eijck C, Festen S, Gerhards M, Groot Koerkamp B, de Hingh I, Kazemier G, Klaase J, de Kleine R, van Laarhoven C, Luyer M, Patijn G, Steenvoorde P, Suker M, Abu Hilal M, Busch O, Besselink M, Dutch Pancreatic Cancer Group (2019) Minimally invasive versus open distal pancreatectomy (LEOP-ARD): a multicenter patient-blinded randomized controlled trial. Ann Sur 269(1):2–9
- 51. van Hilst J, de Rooij T, Klompmaker S, Rawashdeh M, Aleotti F, Al-Sarireh B, Alseidi A, Ateeb Z, Balzano G, Berrevoet F, Björnsson B, Boggi U, Busch OR, Butturini G, Casadei R, Del Chiaro M, Chikhladze S, Cipriani F, van Dam R, Damoli I, van Dieren S, Dokmak S, Edwin B, van Eijck C, Fabre JM, Falconi M, Farges O, Fernández-Cruz L, Forgione A, Frigerio I, Fuks D, Gavazzi F, Gayet B, Giardino A, Groot Koerkamp B, Hackert T, Hassenpflug M, Kabir I, Keck T, Khatkov I, Kusar M, Lombardo C, Marchegiani G, Marshall R, Menon KV, Montorsi M, Orville M, de Pastena M, Pietrabissa A, Poves I, Primrose J, Pugliese R, Ricci C, Roberts K, Røsok B, Sahakyan MA, Sánchez-Cabús S, Sandström P, Scovel L, Solaini L, Soonawalla Z, Souche FR, Sutcliffe RP, Tiberio GA, Tomazic A, Troisi R, Wellner U, White S, Wittel UA, Zerbi A, Bassi C, Besselink MG, Abu Hilal M, European Consortium on Minimally Invasive Pancreatic Surgery (E-MIPS) (2019) Minimally invasive versus open distal pancreatectomy for ductal adenocarcinoma (DIPLOMA): a Pan-European propensity score matched study. Ann Surg 269(1):10-17
- 52. Liu R, Wakabayashi G, Palanivelu C, Tsung A, Yang K, Goh BKP, Chong CC, Kang CM, Peng C, Kakiashvili E, Han HS, Kim HJ, He J, Lee JH, Takaori K, Marino MV, Wang SN, Guo T, Hackert T, Huang TS, Anusak Y, Fong Y, Nagakawa Y, Shyr YM, Wu YM, Zhao Y (2019) International consensus statement on robotic pancreatic surgery. Hepatobiliary Surg Nutr 8(4):345–360
- 53. Loos M, Strobel O, Dietrich M, Mehrabi A, Ramouz A, Al-Saeedi M, Müller-Stich BP, Diener MK, Schneider M, Berchtold C, Feisst M, Hinz U, Mayer P, Giannakis A, Schneider D, Weigand MA, Büchler MW, Hackert T (2021) Hyperamylasemia and acute pancreatitis after pancreatoduodenectomy: two different entities. Surgery 169(2):369–376
- Nentwich MF, El Gammal AT, Lemcke T, Ghadban T, Bellon E, Melling N, Bachmann K, Reeh M, Uzunoglu FG, Izbicki JR, Bockhorn M (2015) Salvage completion pancreatectomies as damage control for post-pancreatic surgery complications: a single-center retrospective analysis. World J Surg 39(6):1550–1556

Publisher's note Springer Nature remains neutral with regard to jurisdictional claims in published maps and institutional affiliations.

